# *Management of Women with Low-grade Squamous Intraepithelial Lesions (LSIL) **

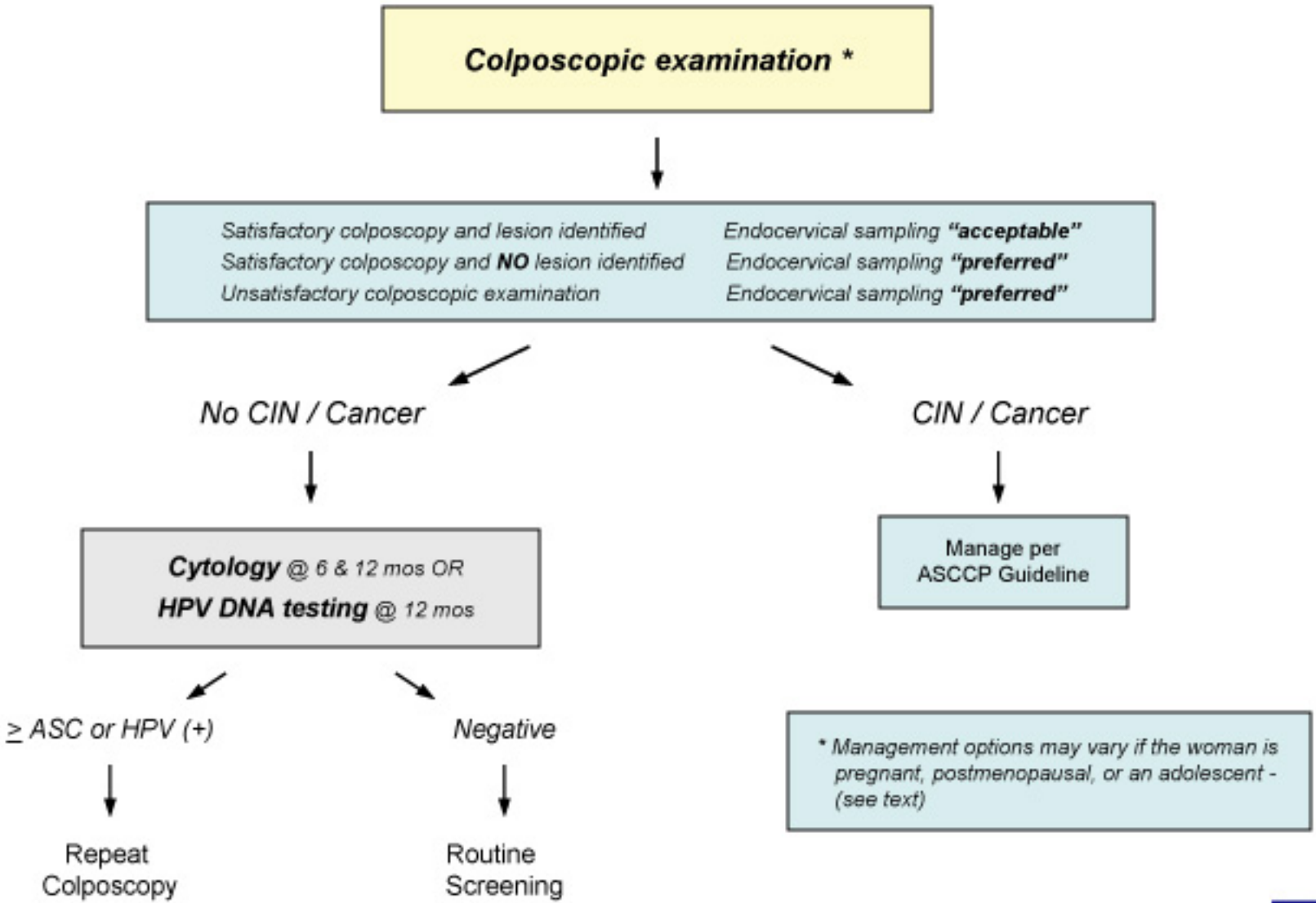


2002, Copyright American Society for Colposcopy and Cervical Pathology